Fahr's Syndrome and Pseudohypoparathyroidism- A rare clinical entity

Richmond Ronald Gomes¹, Moin Shahid²

¹Department of Medicine, Ad-din Women's Medical College Hospital, Dhaka

²Department of Endocrinology, Ad-din Women's Medical College Hospital, Dhaka

Abstract

Physiological intracranial calcification occurs in about 0.3-1.5% of cases. It is asymptomatic and detected incidentally by neuroimaging. Pathological basal ganglia calcification is due to various causes, such as: metabolic disorders, infectious and genetic diseases. Hypoparathyroidism and pseudohypoparathyroidism are the one of the causes of pathological basal ganglia calcification. Besides tetany and seizures this condition is presented by parkinsonism and dementia. Infections (toxoplasmosis, rubella, cytomegalovirus, cysticercosis, AIDS) give multiple and asymmetric intracranial calcification. Inherited and neurodegenerative diseases cause symmetrical, bilateral basal ganglia calcification which is not related to metabolic disorders. Fahr'ssyndrome is a rare entity characterized by the presence of bilateral intracranial calcifications with predilection for the basal ganglia and dentate nuclei. It is commonly associated with endocrine disorders, particularly parathyroid and Vitamin D disturbances. Herein we report a case of pseudohypoparathyroidism revealed by Fahr's disease. (SJDEM 2020/ Vol 10/ No 2)

Key words: basal ganglia, calcification, fahr's syndrome, pseudohypoparathyroidism(PHP)

Correspondence email: rrichi.dmc.k56@gmail.com

ORCHID ID: https://orcid.org/000000225117972

Copyright: This is an open-access article distributed under the terms of the Creative Commons Attribution License, which permits unrestricted use, distribution, and reproduction in any medium, provided the original author and source are credited (CC BY 4.0)

Introduction

Fahr's syndrome is a rare, degenerative, and neuropsychiatric disorder characterized by seizures, extrapyramidal, and neuropsychiatric symptoms as a result of symmetric and bilateral calcifications of the nucleus pallidus, the putamen, the dentate nucleus of the cerebellum (striato-pallido-dentate calcinosis) and the hemispheric white matter at the base of the skull1(2). Fahr's syndrome was first reported in 1930 by Karl Theodor Fahr ⁽³⁾. Diagnostic criteria of Fahr's syndrome are as follows: bilateral calcification of the basal ganglia on neuroimaging, progressive neurologic dysfunction, absence of biochemical abnormalities, and family history consistent with autosomal dominant inheritance (4,5). The term Fahr's disease is used when primary familial brain calcification is present, and the term Fahr's syndrome is used for secondary causes (6). It is an inherited or sporadic neurological disorder with a prevalence of <1/1 000 0002. This syndrome is mostly associated with a disorder of calcium and phosphate metabolism, especially to hypoparathyroidism and pseudo hypoparathyroidism (2,7-⁹⁾, but can also be attributed to other different etiologies, including infectious, metabolic, and genetic diseases(1).PHP is a group of heterogeneous disorders with end-organ resistance of various hormones, especially parathyroid hormone (PTH) (10).

The PTH resistance usually results as hypocalcemia and hyperphosphatemia, leading to basal ganglia (BG)

Calcification ⁽¹¹⁾. Seizures and epilepsy occur commonly in PHP, while Parkinsonism has been seldomly reported ⁽¹²⁾.

Case report

An 18-year-old unmarried girl with a history of repeated hypocalcemic seizure disorder, diagnosed at 7 years, refractory to treatment with phenytoin and valproate, presented with two new episodes of generalised tonicclonic seizures and tingling sensation over perioral regions and both upper and lower limbs for last 2 days.She did not have a history of head trauma, fever, headache, stroke, hypertension, diabetes, thyroid disease, or autoimmune disease. She did not have a family history of epilepsy; furthermore, her brothers, sisters and parents were healthy. Her birth history was uneventful with no history of any perinatal asphyxia, pre term labour or low birth weight. The patient denied any thyroid or other neck surgery. Physical examinations revealed that she had short stature (height: 152cm, weight: 62kg, body mass index [BMI]: 26.8) but round-shaped face, and brachydactyly were absent. There was no knuckle knuckle dimple dimple sign (archibald's sign). Her vital signs were as follows: blood pressure was 110/70 mm Hg; pulse rate was 74 beat per minutes; respiratory rate was 20 breaths per minutes; and body temperature was 36.3°C. Neurological examination revealed clear consciousness, with no cranial nerve abnormalities, no tremor or no bradykinesia. In addition to some cognitive impairment, on examination she had a positive Trousseau sign (flexion of the wrist and metacarpophalangeal joints when blood pressure cuff if inflated above the systolic blood pressure). Chvostek sign was absent. Laboratory studies are shown in table 1. Computer tomography (CT) Brain showed bilateral symmetrical calcification of the caudate nucleus, lenticular nucleus (putamen and globus pallidus), thalamus, paraventricular region (figure 1) and also over both fronto parietalregion (Figure-2)

Table 1: Laboratory Investigations

Investigations	Result	Reference range
Complete Blood Count		
a) Hemoglobin (gm%)	12.3	12-16
b) Total White cell count(/cmm)	5200	4000-11000
c) Total Platelet count(/cmm)	212000	150000-450000
ESR (mm in 1st hour)	16	0-10
Serum Electrolyte(mmol/L)	139	
a) Sodium	4.4	135-145
b) Potassium	28	3.5-5.5
c) Bicarbonate	0.47	24-30
Serum Creatinine(mg/dl)	6.7	0.2-1.1
Serum Calcium(mg/dl)	4.8	8.5-10.5
Serum Albumin(g/dl)	5.7	3.4-5.4
Corrected Serum Calcium(mg/dl)	7.69	
Serum Phosphate(mg/dl)		2.6-4.5

Serum Magnesium(mmol/L)	0.7	0.66-1.2
Intact Parathyroid Hormone(pg/dl)	118.6	11.67
TSH (mU/L)	0.607	0.35-5.5
Serum Hydroxy Vitamin D(ng/dL)	28.33	30-65
Monteux Test(mm in 72 hours)	2	< 5
ANA(U/ml)	5.5	>20
24 hours Urinary calcium(mmol/day)	< 2	10-20
EEG	Secondarily generalized epilepsy	

TORCH panel

Positive IgM and IgG

against HSV-1

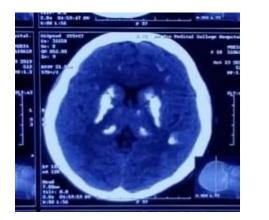

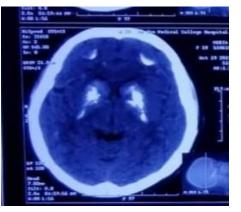

Figure 1 and 2 showing bilateral symmetrical calcification of the caudate nucleus, lenticular nucleus (putamen and globus pallidus), thalamus, paraventricular region and also over both fronto parietal region

She was diagnosed with striatopallidodentatecalcinosis (or Fahr's syndrome) secondary to hypocalcaemia due to Pseudohypoparathyroidism (PHP). As the patient was having no phenotypic abnormalities so type 1 PHP(Albrights hereditary osteodystrophy) was excluded. Differentiation between type 1b, type 1c and type 2 could not be done as there were no facilities for Ellsworth Howard test (urinary excretion of cAMP in response to intravenous PTH) and test to detect GNAS gene mutation. Patient was treated with high dose of calcium carbonate, calcitriol, phosphate binder sevelamer and anti epilepticlamotrigine. During follow up her corrected serum calcium was 9.2mg/dl, s. phosphate was 3.6 mg/dl

Discussion

Fahr's syndrome is suspected to be a calcification of the basal ganglia of the brain based on brain imaging studies of patients with neurological or psychiatric symptoms such as seizure, dyskinesia, dementia, and depression. Related diseases include hyperparathyroidism, hypoparathyroidism, hypoparathyroidism, pseudohypoparathyroidism, hypervitaminosis D, tuberculosis, cytomegalovirus infection, toxoplasmosis, and astrocytoma (24,25).

Pseudohypoparathyroidim is associated witha broad spectrum of clinical manifestations. One of these is Fahr's syndrome, that is characterized by seizures, extrapyramidal, and neuropsychiatric signs as a result of symmetric and bilateral calcifications of the nucleus pallidus, the putamen, the dentate nucleus of the cerebellum (striato-pallido-dentate calcinosis), and hemispheric white matter ^(1,2). In 1930, Karl Theodor Fahr, a German pathologist, first described this syndrome in a case of a man with seizures, and diffuse calcifications of brain vessels, and basal ganglia ⁽³⁾.

The prevalence of Fahr's syndrome is unknown, but an incidence of basal ganglia calcifications (BGC) ranging from 0.3% to 1.2% has been reported in routine radiological examinations ^(13, 14). Kazis13analyzing 7040 computed tomography scan of the brain reported an incidence of 1.02% of symmetrical intracranial calcifications. In this study, all patients who had more extensive calcifications showed clear findings of pseudohypoparathyroidism.

The pathogenic mechanisms of BGC are unknown, although it is believed to be due to poor calcium and phosphorus control in the HPT, associated to hypokalemia, and low calcium/phosphorus ratio⁽⁷⁾. Active role of PTH in basal ganglia physiology may also be involved ⁽⁷⁾. On histopathological study, Fahr's syndrome can be labeled as intracerebral small vessel and perivascular space mineralization primarily of basal ganglia, cerebellar structures and white brain matter ⁽¹⁵⁾, that consists mainly of hydroxyapatite of a nature similar to that found in bones, and other elements (such as, zinc, iron, and magnesium) enmeshed in a protein rich stroma without collagen or mucopolysaccharides^(16,17).

Intracranial calcifications are a common finding in neuroimaging. Although the most common cause of BGC are disorders of calcium and phosphate metabolism, more than fifty clinical conditions have been associated with BGC, including inflammatory, infectious, tumoral, endocrine, hypoxic, vascular, toxic, metabolic, and genetic disorders^(1,18). Among these conditions, the endocrine diseases, hypoparathyroidism, hyperparathyroidism and pseudohypoparathyroidism are the most common causes of Fahr's syndrome ^(2,7,8,9).

About half of the patients with BGC exhibit neuropsychiatric manifestations and deficits. The most common neurological symptoms are headache, vertigo, movement disorders (such as Parkinson's tremor, dystonia, and cerebellar ataxia), myoclonus and seizures (1). Other neurological symptoms consist of stroke like events, speech disorders, coma, cognitive impairment, and syncope (18,19,20,21). The psychiatric symptoms are usually more prominent than the neurologic symptoms in the onset of the disease (8,9). Forty percent of patients with BGC present themselves with psychiatric symptoms at the beginning of disease, and usually precede neurological the manifestations(8,9). The psychiatric symptoms may be composed of a wide variety of symptoms ranging from depression to psychosis (2,8,9,21,22). Among these, cognitive and psychotic disorders are most prominent (8,9).

In the presence of BGC, especially with symptoms, laboratory investigation should be performed to assess the occurrence of hypoparathyroidism and pseudohypoparathyroidism. The typical findings in untreated pseudohypoparathyroidm are high intact PTH levels, hypocalcemia, hyperphosphatemia, normal levels of 1, 25-dihydroxyvitamin D, and relatively low urinary calcium excretion. Laboratory evaluation also should include serum creatinine, and magnesium levels.

The treatment of Fahr's syndrome is directed to the identifiable cause (23). Especially in hypoparathyroidism and pseudohypoparathyroidism, the early treatment can prevent calcifications and neurophysiological disorders (2, 3, and 21). Goswami⁽³⁾ reported a reduced risk of BCG progression with treatment to restore calcium/phosphorus ratio in patients with idiopathic HPT. In symptomatic patients, seizures show poor response to anticonvulsants, and resolution when normal plasma calcium level is reached (2). Parkinsonism is also characterized by resistance to standard treatment, and in early cases may respond to calcium therapy ⁽²⁾. The psychiatric symptoms usually improve with normalization of calcemia, although the dementia has the worst response ⁽²⁾. It is noteworthy that the prognosis is variable, cannot be predicted and is unrelated to the extent of calcifications (21). Death is usually due to neurological deterioration (21).

PHP is classified as different subtypes, including Ia (Albright hereditary osteodystrophy), Ib, Ic, and PHP 212. PHP Ia was the most common subtype and accompanied by a blunted cAMP and phosphaturic response to exogenous PTH due to the end-organ resistance. Besides, the patient of PHP Ia usually had severe albrights hereditary osteodystrophy (AHO), presenting with heterogeneous clinical manifestations, such as short stature, brachydactyly, and soft tissue calcification (10). Genetically, PHP Ia was usually caused by genetic alterations within or upstream of the imprinted GNAS gene, which encodes the Gstimulatory protein alpha (Gs-a)(26). It is also associated with thyroid stimulating hormone resistance. Type 1b Lacks the physical appearance of type 1a, but is biochemically similar. It is associated with a methylation defect in the A/B exon of GNAS1, caused by STX16 disruption. Type 2 Also lacks the physical appearance of type 1a. Since the genetic defect in type 2 is further down the signalling pathway than in type 1, there is a normal cAMP response to PTH stimulation despite the inherent abnormality in calcium regulation. The specific gene is not identified. While biochemically similar, type 1 and 2 disease may be distinguished by the differing urinary excretion of cyclic AMP in response to exogenous PTH.

Some sources also refer to a "type 1c"30. The phenotype is the same as in type 1a, but red blood cells show normal Gs activity. As it is also caused by a GNAS mutation, it is not clear whether it should be considered an entity separate from Ia31.

Brain calcification was usually investigated in pseudohypoparathyroidism due to the hyperphosphatemia. However, in most conditions, seizure and epilepsy are the common clinical manifestations resulting from the calcification of subcortical region and BG, other than Parkinsonism. Few cases were ever reported in this condition. Bradley reported a case in PHP presenting as Parkinsonism, without BG calcification, 27suggesting that the mechanism might also have other pathophysiology, such as impaired neurotransmission.

In addition, the calcification of BG presenting with parkinsonism can also be caused by various of other diseases, such as familial idiopathic BG calcification (Fahr disease), neoplastic, vascular, infectious, and congenital causes, as well as other endocrine/metabolic diseases, including diabetes mellitus, hypoparathyroidism, and hyperparathyroidism ⁽⁵⁾. Apart from the bilateral BG, the diagnosis criteria of Fahr disease usually contain family history, neuropsychiatric symptoms, and no underlying systemic aetiology ⁽²⁸⁾. Further evaluations should be conducted to distinguish PHP from the diseases mentioned above, including serum levels of calcium, phosphate, PTH, TSH, alkaline phosphatase, and calcitonin; CSF examinations; metabolic, inflammatory, and infectious conditions; and heavy mental concentrations ⁽²⁹⁾.

Overall, PHP is a rare actiology for Parkinsonism with calcification of BG. However, markedly improvement could be investigated after the correction of hypocalcaemia and hypophosphatemia. Thus, it is of great meaningful to differentiate PHP from other Parkinsonism, and a family history of seizures may be an indicator for consideration, in addition, several laboratory examinations and brain CT scan can be conducted if necessary.

Conclusion

Despite its rarity, the possibility of Fahr's syndrome should be considered in patients with neuropsychiatric disturbances, seizure disorder. In presence of symmetrical and abnormal bilateral basal ganglia calcification, hypothyroidism, hypoparathyroidism and pseudohypoparathyroism should be investigated. This case report stresses the major benefits of calcium supplementation and calcitriol, phosphate binder and antiepileptic, even with the patient being in advanced stage of disease.

References:

- 1. Swami A, Kar G. Intracranial hemorrhage revealing pseudohypoparathyroidism as a cause of fahr syndrome. Case Rep Neurol Med. 2011; 2011:407567.
- 2. Ramisa J, Ibanez AE, Irigoína RR, Artigasa CF, Comasa LM. Extrapyramidal symptoms due to calcinosiscerebri in a patient with unknown primary hypoparathyroidism. *EndocrinolNutr.* 2012;**59(1):**69-71.
- 3. Fahr T. Idiopathischeverkalkung der hirngefässe. Zentrabl Allg Pathol. 1930;50:129–33.
- 4. Shafaq S, Hafiz MA, Maheen A, et al. Fahr's syndrome: Literature review of current evidence. Orphanet J Rare Dis. 2013;8:156.
- 5. Mufaddel AA, Alhassani GA. Familial idiopathic basal ganglia calcification (Fahr's disease) Neurosciences (Riyadh) 2014;**19(3)**:171–77.
- 6. Perugula ML, Lippmann S. Fahr's disease or Fahr's syndrome? InnovClinNeurosci. 2016;13:45-46.
- Goswami R, Sharma R, Sreenivas V, Gupta N, Ganapathy A, Das S. Prevalence and progression of basal ganglia calcification and its pathogenic mechanism in patients with idiopathic hypoparathyroidism. *ClinEndocrinol (Oxf)*. 2012;77(2):200-206.
- Srivastava S, Bhatia MS, Sharma V, Mahajan S, Rajender G. Fahr's Disease: An Incidental Finding in a Case Presenting with Psychosis. Ger J Psychiatry. 2010;13(2):86-90.
- 9. Senoglu M, Tuncel D, Orhan FO, Yuksel Z, Gokçe M. Fahr's Syndrome: A Report of Two Cases. *Firat Tip Dergisi*. 2007;**12(1)**:70-72.
- 10. Mantovani G. Clinical review: pseudohypoparathyroidism: diagnosis and treatment. J ClinEndocrinolMetab 2011;96:3020-30.
- Maeda SS, Fortes EM, Oliveira UM, et al. Hypoparathyroidism and pseudohypoparathyroidism. Arq Bras Endocrinol Metabol 2006;50:664–73.
- 12. Ritter C, Gobel CH, Liebig T, et al. An epigenetic cause of seizures and brain calcification: pseudohypoparathyroidism. *Lancet* 2015;**385**:1802.
- 13. Kazis AD. Contribution of CT scan to the diagnosis of Fahr's syndrome. ActaNeurol Scand. 1985;71(3):206-211.
- 14. Fenelon G, Gray F, Paillard F, Thibierge M, Mahieux F, Guillani A. A prospective study of patients with CT detected pallidal calcifications. *J NeurolNeurosurg Psychiatry*. 1993;**56(6)**:622-625.
- 15. Unkrig S, Gullotta F, Madea B. MorbusFahr—considerations on a case of sudden death. Forensic Sci Int. 2011;204(1-3):e12-15.
- 16. Konig P. Psychopathological alterations in cases of symmetrical basal ganglia sclerosis. *Biol Psychiatry*. 1989;25(4):459-468.
- 17. Smeyers-Verbeke J, Michotte Y, Pelsmaeckers J, Lowenthal A, Massart DL, Dekegel D, Karcher D. The chemical composition of idiopathic nonarteriosclerotic cerebral calcifications. *Neurology*. 1975;**25(1)**:48-57.
- 18. Baba Y, Broderick DF, Uitti RJ, Hutton ML, Wszolek ZK. Heredofamilial brain calcinosis syndrome. *Mayo Clin Proc.* 2005;80(5):641-651.
- 19. Castro MC, Singer BH. Agricultural settlement and soil quality in the Brazilian Amazon. Popul Environ. 2012;34(1):22-43.
- Al-Jehani H, Ajlan A, Sinclair D. Fahr's Disease Presenting with Aneurysmal Subarachnoid Hemorrhage. J Clin Imaging Sci. 2012;2:27.
- Rastogi R, Singh AK, Rastogi UC, Mohan C, Rastogi V. Fahr'ssyndrome: a rare clinico-radiologicentity. MJAFI 2011;67(2):159-161.
- 22. Gulsun M, Baykiz AF, Kabatas S, Belli H. Fahr's Syndrome three cases presenting with psychiatric signs. *Eur J Gen Med* 2006;**3(1)**:35-40.
- Mitchell DM, Regan S, Cooley MR, Lauter KB, Vrla MC, Becker CB, Burnett-Bowie SA, et al. Long-term follow-up of patients with hypoparathyroidism. J ClinEndocrinolMetab. 2012;97(12):4507-4514.

- 24. Moriwaki Y, Matsui K, Yamamoto T, et al. Cerebral subcortical calcification and hypoparathyroidism a case report and review of the literature. *Jpn J Med.* 1985;24(1):53–56.
- 25. Sava A, Dumitrescu G, Haba D, et al. The Fahr syndrome and the chronic lymphocytic thyroiditis. Rom J MorpholEmbryol. 2013;54:195-200.
- 26. Elli FM, Linglart A, Garin I, et al. The prevalence of GNAS deficiency-related diseases in a large cohort of patients characterized by the EuroPHP network. *J ClinEndocrinolMetab* 2016;**101**:3657–68.
- 27. Evans BK, Donley DK. Pseudohypoparathyroidism, Parkinsonism syndrome, with no basal ganglia calcification. J NeurolNeurosurg Psychiatry 1988;51:709–13.
- 28. Manyam BV. What is and what is not "Fahr's disease". Parkinsonism Related Disord 2005;11:73-80.
- 29. Bonazza S, La Morgia C, Martinelli P, et al. Strio-pallido-dentate calcinosis: a diagnostic approach in adult patients. *NeurolSci* 2011;**32**:537–45
- 30. Aldred MA (May 2006). "Genetics of pseudohypoparathyroidism types Ia and Ic". J. Pediatr. Endocrinol. Metab. 19 (2): 635-40.
- Bastepe, M (2008). "The GNAS locus and pseudohypoparathyroidism". Advances in Experimental Medicine and Biology. 626: 27–4